



Figure 13

*Trypanoplasma (Cryptobia) salmositica*, a hemoflagellate, in peripheral blood smear of a young rainbow trout. Note prominent basophilic kinetoplast.

Leishman-Giemsa stain. X4000.

(Courtesy of C. D. Becker)

Figure 14

*T. salmositica* in the gill blood vessels of an infected steelhead, *O. mykiss* (arrows).

M-G G stain. X800.

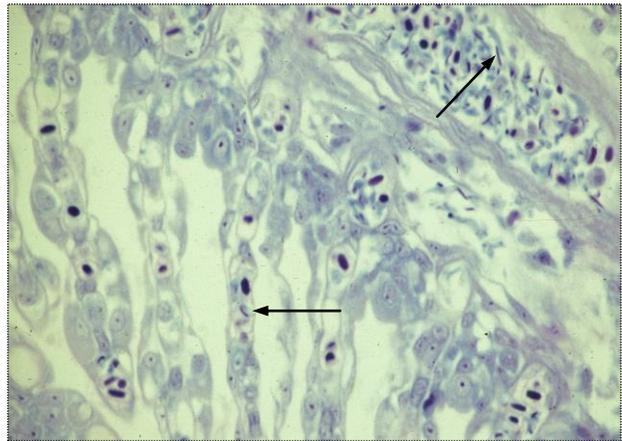

Figure 15

*T. salmositica* with prominent kinetoplasts (arrows) in the central vein of the liver of a fingerling Chinook salmon.

M-G G stain. X800.

