

Figure 43

PKD infected 5-month-old rainbow trout kidney showing several *T. bryosalmonae*. Note PKD organism stained light magenta when stained with PAS (periodic acid-Schiff) stain (arrow). X700.

(Courtesy of C. E. Smith)

Figure 44

PKD organism, *T. bryosalmonae* (arrow), in the gill lamella of an infected rainbow trout.

H&E stain. X1600.

(Courtesy of C. E. Smith)

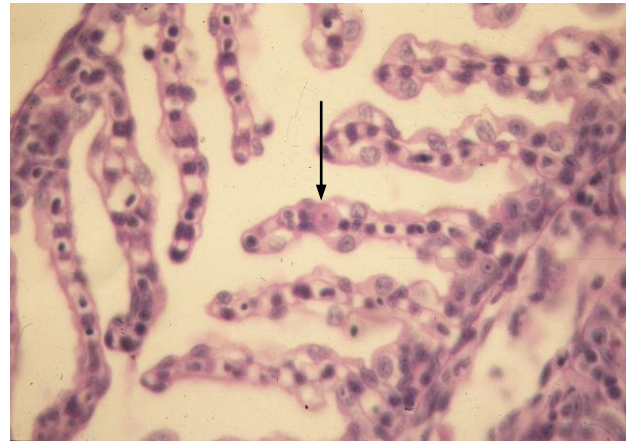

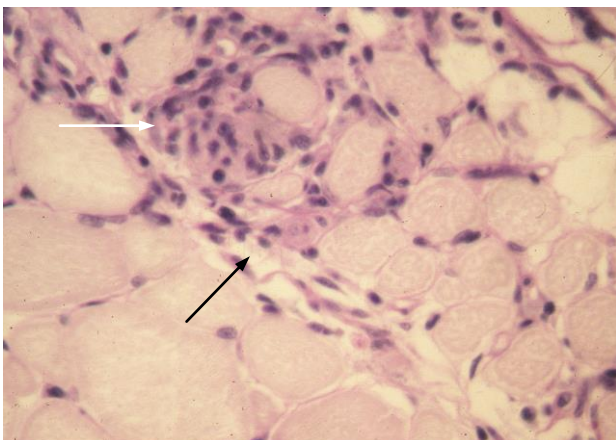

Figure 45

*T. bryosalmonae* (black arrow) in the dorsal muscle of an infected rainbow trout. Note the inflammatory response (white arrow).

H&E stain. X1600.